

AmeriHealth Caritas Louisiana

National Imaging Associates, Inc.	
Clinical guidelines	Original Date: September 1997
THORACIC SPINE CT	
CPT Codes: 72128, 72129, 72130	Last Revised Date: March 2022May
	<u>2023</u>
Guideline Number: NIA_CG_043	Implementation Date: January 20234

GENERAL INFORMATION

- It is an expectation that all patients receive care/services from a licensed clinician. All
 <u>appropriate supporting documentation, including recent pertinent office visit notes, laboratory</u>
 <u>data, and results of any special testing must be provided. If applicable: All prior relevant imaging</u>
 <u>results and the reason that alternative imaging cannot be performed must be included in the</u>
 <u>documentation submitted.</u>
- Where a specific clinical indication is not directly addressed in this guideline, medical necessity determination will be made based on widely accepted standard of care criteria. These criteria are supported by evidence-based or peer-reviewed sources such as medical literature, societal guidelines and state/national recommendations.

INDICATIONS FOR THORACIC SPINE CT

⁺If there is a combination request* for an overlapping body part, either requested at the same time or sequentially (within the past 3 months) the results of the prior study should be:

- Inconclusive or show a need for additional or follow up imaging evaluation OR
- The office notes should clearly document an indication why overlapping imaging is needed and how it will change management for the patient (the entire spinal cord and/or autonomic postganglionic chain must be assessed)

(*Unless approvable in the combination section as noted in the guidelines)

For evaluation of neurologic deficits when Thoracic Spine MRI is contraindicated or inappropriate¹⁻³

• With any of the following new neurological deficits documented on physical exam

^{*-}National Imaging Associates, Inc. (NIA) is a subsidiary of Magellan Healthcare, Inc.

^{*}National Imaging Associates, Inc. (NIA) is a subsidiary of Evolent Health LLC. © 1997-2024 National Imaging Associates, Inc., All Rights Reserved.

- Extremity muscular weakness (and not likely caused by plexopathy, or peripheral neuropathy)^{4, 5}
- O Pathologic (e.g., Babinski, Chaddock Sign) or abnormal reflexes⁶reflexes
- Pathologic (e.g., Babinski, Lhermitte's sign, Chaddock Sign, Hoffman's and other upper motor neuron signs); OR abnormal deep tendon reflexes (and not likely caused by plexopathy, or peripheral neuropathy)
- Absent/decreased sensory changes along a particular thoracic dermatome (nerve distribution): pin prick, touch, vibration, proprioception, or temperature weakness (and not likely caused by plexopathy, or peripheral neuropathy)
- Upper or lower extremity increase muscle tone/spasticity and likely localized to the thoracic spinal cord
- New onset bowel or bladder dysfunction (e.g., retention or incontinence) not related to an inherent bowel or bladder process
- Gait abnormalities (see <u>Table 1</u> for more details)
- Suspected cord compression with any neurological deficits as listed above
- Toe walking in a child when associated with upper motor neuron signs including hyperreflexia, spasticity; or orthopedic deformity with concern for spinal cord pathology (e.g., pes cavus, clawed toes, leg or foot length deformity (excluding tight heel cords))

For evaluation of back pain with any of the following when Thoracic Spine MRI is contraindicated 7-106-9

- With new or worsening objective <u>neurologic deficits</u> on exam, as above
- Failure of conservative treatment* for at least six (6) weeks within the last six (6) months¹¹¹⁰
- With progression or worsening of symptoms during the course of conservative treatment*
- With an abnormal electromyography (EMG) or nerve conduction study (if performed) indicating a thoracic radiculopathy. (EMG is not recommended to determine the cause of axial lumbar, thoracic, or cervical spine pain)¹²¹¹
- Isolated thoracic pain in pediatric population¹³ conservative care not required if red flags present
 - <u>Red flags that prompt imaging should include the presence of:</u> <u>Isolated back pain in</u> <u>pediatric population¹² – conservative care not required if red flags present. Red flags</u> <u>that prompt imaging include any of the following:</u>
 - ____Age 5 or younger, OR
 - Constant pain, OR
 - Pain lasting > 4 weeks, OR
 - ___Abnormal neurologic examination, <u>OR</u>
 - Early morning stiffness and/or gelling; OR
 - Or Night pain that prevents or disrupts sleep; OR
 - ___Radicular pain; fever; OR



- <u>Fever or</u> weight loss; or malaise; OR
- Postural changes (e.g., kyphosis or scoliosis); and), OR
- Limp (or refusal to walk in a younger child < 5yo) AND initial radiographs have been performed^{14, 15}

As part of initial pre-operative/post-operative/procedural evaluation ("CT best examination to assess for hardware complication, extent of fusion<u>" and pseudoarthrosis</u>^{16,1713,14} and MRI for cord, nerve root compression, disc pathology, or post-op infection)

If ordered by Neurosurgeon or orthopedic surgeon for purposes of surgical planning. A contraindication to MRI is not required

- For preoperative evaluation/planning
- CT discogram
- Evaluation of post operative pseudoarthrosis after initial x-rays (CT should not be done before 6 months after surgery)
- CSF leak highly suspected and supported by patient history and/or physical exam findings (leak (known or suspected spontaneous (idiopathic) intracranial hypotension (SIH), post lumbar puncture headache, post spinal surgery headache, orthostatic headache, rhinorrhea or otorrhea, or cerebrospinal-venous fistula -preferred exam CT myelogram)⁴⁸¹⁵
- Prior to spinal cord stimulator to exclude canal stenosis if no prior imaging of the thoracic spine has been done recently and MRI is contraindicated
- A follow-up study may be needed to help evaluate a patient's progress after treatment, procedure, intervention, or surgery in the last 6 months. Documentation requires a medical reason that clearly indicates why additional imaging is needed for the type and area(s) requested (routine surveillance post-op not indicated without symptoms)
- Surgical infection as evidenced by signs/symptoms, laboratory, or prior imaging findings
- New or changing neurological deficits or symptoms post-operatively ^{16, 19} see <u>neurological deficit-section</u> above
- When combo requests are submitted (i.e., MRI and CT of the spine), the office notes should clearly document the need for both studies to be done simultaneously, i.e., the need for both soft tissue and bony anatomy is required ²⁰¹⁷
 - Combination requests where both thoracic spine CT and MRI thoracic spine are both approvable (not an all-inclusive list):
 - OPLL (Ossification of posterior longitudinal ligament)
 - Most common in cervical spine (rare but more severe in thoracic spine)²¹¹⁸
 - Pathologic or complex fractures
 - Malignant process of spine with both bony and soft tissue involvement
 - Clearly documented indication for bony and soft tissue abnormality where assessment will change management for the patient

Page **3** of **28** Thoracic Spine CT



For evaluation of suspected myelopathy when Thoracic Spine MRI is contraindicated²²⁻²⁶¹⁹⁻²³

- Does NOT require conservative care
- Progressive symptoms including unsteadiness; broad-based gait; increased muscle tone; pins and needles sensation; weakness and wasting of the lower limbs; diminished sensation to light touch, temperature, proprioception, and vibration; limb hyperreflexia and pathologic reflexes; bowel and bladder dysfunction in more severe cases
- Any of the <u>neurological deficits</u> as noted above

For evaluation of trauma or acute injury²⁷²⁴

- Presents with any of the following <u>neurological deficits</u> as above
- With progression or worsening of symptoms during the course of <u>a trial of</u> conservative treatment*
- History of underlying spinal abnormalities (i.e., ankylosing spondylitis, diffuse idiopathic skeletal hyperostosis) (Both MRI and CT would be approvable)²⁸⁻³⁰²⁵⁻²⁷
- When the patient is clinically unevaluable or there are preliminary imaging findings (x-ray or CT) needing further evaluation

("MRI and CT provide complementary information. When indicated It is appropriate to perform both examinations") 2724

For evaluation of known fracture or known/new compression fractures with worsening back pain^{27, 31}

For evaluation of known fracture or known/new compression fractures with worsening back pain^{24, 28}

- To assess union of a fracture when physical examination, plain radiographs, or prior imaging suggest delayed or non-healing
- To determine the position of fracture fragments
- With history of malignancy (if MRI is contraindicated or cannot be performed)
- With an associated new focal <u>neurologic deficit</u> as above³² as above²⁹
- Prior to a planned surgery/intervention or if the results of the CT will change management

CT myelogram: When MRI cannot be performed/contraindicated/surgeon preference³³⁻³⁷³⁰⁻³⁴

- When signs and symptoms are inconsistent or not explained by the MRI findings
- Demonstration of the site of a CSF leak (known or suspected spontaneous (idiopathic) intracranial hypotension (SIH), post lumbar puncture headache, post spinal surgery headache, orthostatic headache, rhinorrhea or otorrhea, or cerebrospinal-venous fistula)
- Surgical planning, especially regarding to the nerve roots or evaluation of dural sac

Page **4** of **28** Thoracic Spine CT

For evaluation of tumor, cancer, or metastasis with any of the following:

(MRI is usually the preferred study- CT may be needed to further characterize solitary indeterminate lesions seen on MRI)³⁸

(MRI is usually the preferred study- CT may be needed to further characterize solitary indeterminate lesions seen on MRI)³⁵

• Primary tumor

- Initial staging or re-staging of a known primary spinal tumor³⁹
 - o Initial staging primary spinal tumor³⁶
 - Follow-up of known primary cancer of patient undergoing active treatment within the past year or as per surveillance imaging guidance for that cancer
 - Known spinal tumor with new signs or symptoms (e.g., new or increasing nontraumatic pain, physical, laboratory, and/or imaging findings)
- With an associated new focal <u>neurologic deficit</u> as above³²

o as above²⁹

- Metastatic tumor
 - With evidence of metastasis on bone scan needing further clarification OR inconclusive findings on a prior imaging exam
 - With an associated new focal neurologic deficit³²²⁹
 - Known malignancy with new signs or symptoms (e.g., new or increasing nontraumatic pain, radiculopathy or neck pain that occurs at night and wakes the patient from sleep with known active cancer, physical, laboratory, and/or imaging findings) in a tumor that tends to metastasize to the spine^{40, 4137, 38}

For<u>Further</u> evaluation of <u>inconclusive</u>/indeterminate findings on prior imaging <u>(unless follow</u> up is otherwise specified within the guideline):

- For initial evaluation of an inconclusive finding on a prior imaging report that requires further clarification. When MRI cannot be performed, is contraindicated, or CT is preferred to characterize the finding.
- One follow-up exam <u>of a prior indeterminate MR/CT finding</u> to ensure no suspicious <u>interval</u> change has occurred <u>in prior imaging finding</u>...(No further surveillance unless specified as highly suspicious or change was found on last follow-up exam...) (When MRI cannot be performed-or, is contraindicated, or CT is preferred to characterize the finding⁴⁴.)

Indication for combination studies for the initial pre-therapy staging of cancer, OR active monitoring for recurrence as clinically indicated, OR evaluation of suspected metastases

S concurrent studies to include CT or MRI of any of the following areas as appropriate depending on the cancer: Neck, Abdomen, Pelvis, Chest, Brain, Cervical Spine, Thoracic Spine, or Lumbar Spine

Page **5** of **28** Thoracic Spine CT For evaluation of known or suspected infection <u>/ (osteomyelitis)</u>, abscess <u>or inflammatory</u> <u>disease</u> when Thoracic MRI is contraindicated <u>or cannot be performed</u>^{42,4339,40}

- As evidenced by signs and/or symptoms, laboratory (i.e., abnormal white blood cell count, ESR and/or CRP) or prior imaging findings⁴⁴⁴¹
- Follow-up imaging of infection
 - With worsening symptoms/laboratory values (i.e., white blood cell count, ESR/CRP) or radiographic findings⁴⁵⁴²

Spondyloarthropathies

For evaluation of known or suspected inflammatory disease when MRI is contraindicated or cannot be performed²⁸

• Ankylosing Spondylitis/Spondyloarthropathies with non-diagnostic or indeterminate x-ray and appropriate rheumatology workup

For evaluation of spine abnormalities related to immune system suppression, e.g., HIV, chemotherapy, leukemia, or lymphoma when Thoracic MRI is contraindicated⁴²³⁹

• As evidenced by signs/symptoms, laboratory, or prior imaging findings

Other Indications for a Thoracic Spine CT when MRI is contraindicated or cannot be performed

(Note- See <u>combination requests</u>, below, for initial advanced imaging assessment and preoperatively)

- Tethered cord, or spinal dysraphism (known or suspected) based on preliminary imaging, neurological exam, and/or high-risk cutaneous stigmata⁴⁶⁻⁴⁸⁴³⁻⁴⁵
- Known Arnold-Chiari syndrome (For <u>initial imaging initial imaging (one-time initial</u> <u>modality assessment)</u> see combination below)
 - Known Chiari I malformation without syrinx or hydrocephalus, follow-up imaging after initial diagnosis with new or changing signs/symptoms or exam findings consistent with spinal cord pathology⁴⁹⁶
 - o Known Chiari II (Arnold-Chiari syndrome), III, or IV malformation
- Syrinx or syringomyelia (known or suspected)
 - With neurologic findings and/or predisposing conditions (e.g., Chiari malformation, prior trauma, neoplasm, arachnoiditis, severe spondylosis)⁵⁰
 - With neurologic findings and/or predisposing conditions (e.g., Chiari malformation, prior trauma, neoplasm, arachnoiditis, severe spondylosis)⁴⁷
 - \circ $\;$ To further characterize a suspicious abnormality seen on prior imaging
 - Known syrinx with new/worsening symptoms

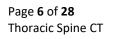

- Toe walking in a child with signs/symptoms of myelopathy localized to the Thoracic Spine
- Suspected neuroinflammatory Conditions/Diseases (e.g., sarcoidosis, Behcet's)
 - After detailed neurological exam and <u>basic testing completed</u><u>appropriate initial</u> work up

COMBINATION STUDIES WITH THORACIC SPINE CT WHEN MRI IS CONTRAINDICATED OR CANNOT BE PERFORMED OR SURGEON PREFERENCE

Cervical and Thoracic CT

- Initial evaluation of known or suspected syrinx or syringomyelia
 - With neurologic findings and/or predisposing conditions (e.g., Chiari malformation, prior trauma, neoplasm, arachnoiditis, severe spondylosis⁵⁰,⁴⁷)
 - To further characterize a suspicious abnormality seen on prior imaging
 - Known syrinx with new/worsening symptom

Any combination of Cervical and/or Thoracic and/or Lumbar CTs

Note: These body regions might be evaluated separately or in combination as documented in the clinical notes by physical examination findings (e.g., localization to a particular segment of the spinal cord), patient history, and other available information, including prior imaging.

Exception Indications for combination studies^{51, 52}: Are approved indications as noted below and being performed in children who will need anesthesia for the procedure

Exception- Indications for combination studies^{48, 49}: Are approved indications as noted below and being performed in children who will need anesthesia for the procedure

- Any combination of these studies for:
 - Survey/complete initial assessment of infant/child with congenital scoliosis or juvenile idiopathic scoliosis under the age of 10⁵³⁻⁵⁵⁵⁰⁻⁵² (e.g., congenital scoliosis, idiopathic scoliosis, scoliosis with vertebral anomalies)
 - In the presence of neurological deficit, progressive spinal deformity, or for preoperative planning⁵⁶
 - Back pain with known vertebral anomalies (hemivertebrae, hypoplasia, agenesis, butterfly, segmentation defect, bars, or congenital wedging) in a child on preliminary imaging
 - In the presence of neurological deficit, progressive spinal deformity, or for preoperative planning⁵³
 - <u>Back pain with known vertebral anomalies (hemivertebrae, hypoplasia, agenesis, butterfly, segmentation defect, bars, or congenital wedging) in a child on preliminary imaging</u>
 - Scoliosis with any of the following 5754:

- Progressive spinal deformity;
- Neurologic deficit (new or unexplained);
- Early onset;
- Atypical curve (e.g., short segment, >30' kyphosis, left thoracic curve, associated organ anomalies);
- Pre-operative planning; OR
- When office notes clearly document how imaging will change management
- Arnold-Chiari malformations^{58, 5955, 56}
 - o Arnold-Chiari I
 - For evaluation of spinal abnormalities associated with initial diagnosis of Arnold-Chiari Malformation. (C/T/L spine due to association with tethered cord and syringomyelia), and initial imaging has not been completed^{47, 5344, 50}
 - Arnold-Chiari II-IV For initial evaluation and follow-up as appropriate
 - Usually associated with open and closed spinal dysraphism, particularly meningomyelocele)
- Tethered cord, or spinal dysraphism (known or suspected) based on preliminary imaging, neurological exam, and/or high-risk cutaneous stigmata,⁴⁶⁻⁴⁸⁴³⁻⁴⁵ when anesthesia required for imaging⁶⁰⁵⁷ (e.g., meningomyelocele, lipomeningomyelocele, diastematomyelia, fatty/thickened filum terminale, and other spinal cord malformations)
- Oncological Applications (e.g., primary nervous system, metastatic)
 - Drop metastasis from brain or spine (imaging also includes brain; CT spine imaging in this scenario is usually CT myelogram)- See <u>Overview</u>
 - Suspected leptomeningeal carcinomatosis (LC)⁶¹- See <u>Suspected leptomeningeal</u> carcinomatosis (LC)⁵⁸- See <u>Overview</u>
 - Any combination of these for spinal survey in patient with metastases
 - o Tumor evaluation and monitoring in neurocutaneous syndromes

 CSF leak highly suspected and supported by patient history and/or physical exam findings (leak (known or suspected spontaneous (idiopathic) intracranial hypotension (SIH), post lumbar puncture headache, post spinal surgery headache, orthostatic headache, rhinorrhea or otorrhea, or cerebrospinal venous fistula preferred exam CT myelogram))¹⁸

- CSF leak highly suspected and supported by patient history and/or physical exam findings (leak (known or suspected spontaneous (idiopathic) intracranial hypotension (SIH), post lumbar puncture headache, post spinal surgery headache, orthostatic headache, rhinorrhea or otorrhea, or cerebrospinal-venous fistula -preferred exam CT myelogram))¹⁵
- CT myelogram when meets above guidelines and MRI is contraindicated or for surgical planning
- Post-procedure (discogram) CT



BACKGROUND

Computed tomography is used for the evaluation, assessment of severity, and follow-up of diseases of the spine. Its use in the thoracic spine is limited, however, due to the lack of epidural fat in this part of the body. CT myelography improves the contrast severity of CT, but it is also invasive. CT may be used for conditions, e.g., degenerative changes, infection, and immune suppression, when magnetic resonance imaging (MRI) is contraindicated. It may also be used in the evaluation of tumors, cancer, or metastasis in the thoracic spine, and it may be used for preoperative and post-surgical evaluations. CT obtains images from different angles and uses computer processing to show a cross-section of body tissues and organs. CT is fast and is often performed in acute settings. It provides good visualization of cortical bone.

OVERVIEW

Ankylosing Spondylitis/Spondyloarthropathies can cause back or sacroiliac pain of insidious onset (usually > 3 month), associated with morning stiffness not relieved with rest (usually age at onset <40). They are associated with any of the following^{62 65}:

- Sedimentation rate and/or C-reactive protein (not an essential criteria)
- HLA B27 (not an essential criteria)
- Non-diagnostic or indeterminate x-ray
- Personal or family history of sacroiliitis, peripheral inflammatory arthritis, and/or inflammatory bowel disease

*Conservative Therapy – (Spine) should include a multimodality approach consisting of a combination of active and inactive components. Inactive components, such as rest, ice, heat, modified activities, medical devices, acupuncture and/or stimulators, medications, injections (epidural, facet, bursal, and/or joint, not including trigger point), and diathermy can be utilized. Active modalities may consist of physical therapy, a physician-supervised home exercise program**, regular osteopathic manipulative medicine treatments (OMT), and/or chiropractic care when considered safe and appropriate.

****Home Exercise Program - (HEP)/Therapy** – the following elements are required to meet guidelines for completion of conservative therapy^{10, 179, 14}:

- Information provided on exercise prescription/plan AND
- Follow-up with member with documentation provided regarding lack of improvement (failed) after completion of HEP (after suitable 6-week period), or inability to complete HEP due to physical reason- i.e., increased pain, inability to physically perform exercises. (Patient inconvenience or noncompliance without explanation does not constitute "inability to complete" HEP).
- Dates and duration of failed PT, physician-supervised HEP, or chiropractic treatment should be documented in the original office notes or an addendum to the notes.

Page 9 of 28

Table 1: Gait and spine imaging 66 71 59-64

Gait	Characteristic	Work up/Imaging
Hemiparetic	Spastic unilateral, circumduction	Brain and/or, Cervical spine imaging
		based on associated symptoms
Diplegic	Spastic bilateral, circumduction	Brain, Cervical and Thoracic Spine
		imaging
Myelopathic	Wide based, stiff, unsteady	Cervical and/or Thoracic spine MRI
		based on associated symptoms
Cerebellar ataxic	Broad based, clumsy, staggering,	Brain imaging see Brain MRI Guideline
	lack of coordination, usually also	
	with limb ataxia	
Apraxic	Magnetic, shuffling, difficulty	Brain imaging see Brain MRI Guideline
	initiating	
Parkinsonian	Stooped, small steps, rigid,	Brain Imaging see Brain MRI Guideline
	turning en bloc, decreased arm	
	swing	
Choreiform	Irregular, jerky, involuntary	Medication review, consider brain
	movements	imaging as per movement disorder
		Brain MR guidelines
Sensory ataxic	Cautious, stomping, worsening	EMG, blood work, consider spinal
	without visual input (ie +	(cervical or thoracic cord imaging)
	Romberg)	imaging based on EMG
Neurogenic	Steppage, dragging of toes	 EMG initial testing;
		• BUT if there is a foot drop, lumbar
		spine MRI is appropriate without
		EMG
		• Pelvis MR if there is evidence of
		plexopathy
Vestibular	Insecure, veer to one side, worse	Consider Brain/IAC MRI as per GLsee
	when eyes closed, vertigo	Brain MRI Guideline

Myelopathy – Symptom severity varies, and a high index of suspicion is essential for making the proper diagnosis in early cases. Symptoms of pain and radiculopathy may not be present. The natural history of myelopathy is characterized by neurological deterioration. The most frequently encountered symptom is gait abnormality (86%), followed by increased muscular reflexes (79.1%), pathological reflexes (65.1%), paresthesia of upper limb (69.8%), and pain (67.4%).⁷²⁶⁵

CT and Infection of the spine – Infection of the spine is not easy to differentiate from other spinal disorders, e.g., degenerative disease, spinal neoplasms, and non-infective inflammatory

Page **10** of **28** Thoracic Spine CT



*National Imaging Associates, Inc. (NIA) is a subsidiary of Evolent Health LLC. © 1997-2024 National Imaging Associates, Inc., All Rights Reserved. lesions. Infections may affect different parts of the spine, e.g., vertebrae, intervertebral discs, and paraspinal tissues. Imaging is important to obtain early diagnosis and treatment to avoid permanent neurology deficits. When MRI is contraindicated, CT may be used to evaluate infections of the spine.

CT and Degenerative Disc Disease – Degenerative disc disease is very common. CT may be indicated when MRI is contraindicated and when chronic degenerative changes are accompanied by conditions, e.g., new neurological deficits; onset of joint tenderness of a localized area of the spine; new abnormal nerve conductions studies; exacerbation of chronic back pain unresponsive to conservative treatment; and unsuccessful physical therapy/home exercise program.

Infection, Abscess, or Inflammatory disease

- Most common site is the lumbar spine (58%), followed by the thoracic spine (30%) and the cervical spine (11%) (Graeber, 2019)
- High risk populations (indwelling hardware, history of endocarditis, IVDA, recent procedures) with appropriate signs/symptoms-

CT Myelogram – Myelography is the instillation of intrathecal contrast media under fluoroscopy. Patients are then imaged with CT to evaluate for spinal canal pathology. Although this technique has diminished greatly due to the advent of MRI and its non-invasiveness and superior soft-tissue contrast, myelography is still a useful technique for conventional indications, such as spinal stenosis, when MRI is contraindicated-or, nondiagnostic, or surgeon preference (see guidelines above), brachial plexus injury in neonates, radiation therapy treatment planning, and cerebrospinal fluid (CSF) leak.⁷³⁶⁶

Cauda Equina Syndrome

- Symptoms include severe back pain or sciatica along with one or more of the following:
 - Saddle anesthesia loss of sensation restricted to the area of the buttocks, perineum, and inner surfaces of the thighs (areas that would sit on a saddle)
 - Recent bladder/bowel dysfunction
 - Achilles reflex absent on both sides
 - ⊖ Sexual dysfunction that can come on suddenly
 - Absent anal reflex and bulbocavernosus reflex

Back Pain with Cancer History Back Pain with Cancer History Bone is the third most common site of metastases after the liver and the lungs, and approximately two-thirds of all osseous metastases occur in the spine. Approximately 60–70% of patients with systemic cancer will have spinal metastasis. Radiographic (x-ray) examination should be performed in cases of back pain when a patient has a cancer history, but without known active cancer or a tumor that tends to metastasize to the spine. This can make a diagnosis in many cases. This may occasionally allow for selection of bone scan in lieu of MRI in some cases. When

Page **11** of **28** Thoracic Spine CT



radiographs do not answer the clinical question, then MRI may be appropriate after a consideration of conservative care.

"Neoplasms causing VCF (vertebral compression fractures) include:<u>1</u>) primary bone neoplasms, such as hemangioma <u>(aggressive type)</u> or giant cell tumors, and tumor-like conditions causing bony and cellular remodeling, such as aneurysmal bone cysts, or Paget's disease (osteitis deformans); <u>infiltrative</u>; <u>2</u>) primary malignant neoplasms including but not limited to multiple myeloma and lymphoma; and <u>3</u>) metastatic neoplasms."³¹²⁸

Most common spine metastasis involving primary metastasis originate from the following tumors in descending order: breast (21%), lung (19%), prostate (7.5%), renal (5%), gastrointestinal (4.5%), and thyroid (2.5%). While all tumors can seed to the spine, the cancers mentioned above metastasize to the spinal column early in the disease process.⁴⁰³⁷

Drop Metastases⁷⁴Drop Metastases⁶⁷ – Drop metastases are intradural extramedullary spinal metastases that arise from intracranial lesions. Common examples of intracranial neoplasms that result in drop metastases include pineal tumors, ependymomas, medulloblastomas, germinomas, primitive neuroectodermal tumors (PNET), glioblastomas multiform, anaplastic astrocytomas, oligodendrogliomas and less commonly choroid plexus neoplasms and teratomas.

Leptomeningeal Carcinomatosis⁷⁵⁶⁸ – Leptomeningeal carcinomatosis is a complication of cancer in which cancerous cells spread to the membranes (meninges) that covers the brain and spinal cord. The most common solid tumors that involve the leptomeninges are breast, lung, melanoma, gastrointestinal, and primary central nervous system tumors.



Table 2: MRICT and Cutaneous Stigmata 7669

High RiskIntermediate RiskLow RiskHypertrichosisCapillaryCoccygeal dimpleInfantilemalformations (alsoLight hairhemangiomareferred to as NFS orIsolated café au laitAtretic meningocelesalmon patch whenspotsDSTpink and poorlyMongolian spotsSubcutaneousdefined or PWSHypo- andlipomawhen darker red andhypermelanoticCaudal appendagewell-defined)Deviated or forkedhemangiomas inImage of the sector of	Risk Stratification for Various Cutaneous Markers		
 Infantile malformations (also hemangioma Atretic meningocele salmon patch when pink and poorly Subcutaneous lipoma Caudal appendage Segmental Light hair Light hair Light hair Subcutaneous defined or PWS macules or papules Segmental 	<u>High Risk</u>	Intermediate Risk	Low Risk
association with • Nonmidline lesions LUMBAR [‡] syndrome	 Infantile hemangioma Atretic meningocele DST Subcutaneous lipoma Caudal appendage Segmental hemangiomas in association with 	malformations (also referred to as NFS or salmon patch when pink and poorly defined or PWS when darker red and	 Light hair Isolated café au lait spots Mongolian spots Hypo- and hypermelanotic macules or papules Deviated or forked gluteal cleft



REFERENCES

<u>1. Evidence-Based Clinical Guidelines for Multidisciplinary Spine Care: Diagnosis and</u></u> <u>Treatment of Cervical Radiculopathy from Degenerative Disorders. North American Spine</u> Society (NASS). Updated 2010. Accessed December 1, 2022.

https://www.spine.org/Portals/0/Assets/Downloads/ResearchClinicalCare/Guidelines/Cervic alRadiculopathy.pdf

2. Acharya AB, Fowler JB. Chaddock Reflex. StatPearls Publishing. Updated June 27, 2022. Accessed December 1, 2022. https://www.ncbi.nlm.nih.gov/books/NBK519555/

3. Albert TJ, Murrell SE. Surgical management of cervical radiculopathy. *J Am Acad Orthop* Surg. Nov-Dec 1999;7(6):368-76. doi:10.5435/00124635-199911000-00003

4. Moore KR, Tsuruda JS, Dailey AT. The value of MR neurography for evaluating extraspinal neuropathic leg pain: a pictorial essay. *AJNR Am J Neuroradiol*. Apr 2001;22(4):786-94.

5. Dydyk AM, Hameed S. Lumbosacral Plexopathy. StatPearls Publishing

<u>Copyright © 2022, StatPearls Publishing LLC. Updated March 26, 2022. Accessed November</u> 16, 2022. https://www.ncbi.nlm.nih.gov/books/NBK556030/

6. Allegri M, Montella S, Salici F, et al. Mechanisms of low back pain: a guide for diagnosis and therapy. *F1000Res*. 2016;5doi:10.12688/f1000research.8105.2

7. American Association of Neurological Surgeons, Congress of Neurological Surgeons. Five things physicians and patients should question: Don't obtain imaging (plain radiographs, magnetic resonance imaging, computed tomography [CT], or other advanced imaging) of the spine in patients with non-specific acute low back pain and without red flags. Choosing Wisely Initiative ABIM Foundation. Updated 2014. Accessed November 19, 2022.

https://www.choosingwisely.org/clinician-lists/american-association-neurological-surgeonsimaging-for-nonspecific-acute-low-back-pain/

8. Jarvik JG, Gold LS, Comstock BA, et al. Association of early imaging for back pain with clinical outcomes in older adults. *Jama*. Mar 17 2015;313(11):1143-53. doi:10.1001/jama.2015.1871

9. Last AR, Hulbert K. Chronic low back pain: evaluation and management. *Am Fam Physician*. Jun 15 2009;79(12):1067-74.

10. Eubanks JD. Cervical radiculopathy: nonoperative management of neck pain and radicular symptoms. *Am Fam Physician*. Jan 1 2010;81(1):33-40.

11. North American Spine Society. Five things physicians and patients should question: Don't use electromyography (EMG) and nerve conduction studies (NCS) to determine the cause of axial lumbar, thoracic or cervical spine pain. Choosing Wisely Initiative ABIM Foundation. Updated 2019. Accessed December 1, 2022. https://www.choosingwisely.org/clinician-lists/nass-emg-nerve-conduction-studies-to-determine-cause-of-spine-pain/

12. American College of Radiology. ACR Appropriateness Criteria®Back Pain–Child. American College of Radiology (ACR). Updated 2016. Accessed December 1, 2022.

https://acsearch.acr.org/docs/3099011/Narrative/

13. Rao D, Scuderi G, Scuderi C, Grewal R, Sandhu SJ. The Use of Imaging in Management of Patients with Low Back Pain. *J Clin Imaging Sci.* 2018;8:30. doi:10.4103/jcis.JCIS_16_18

14. American College of Radiology. ACR Appropriateness Criteria[®] Low Back Pain. American College of Radiology (ACR). Updated 2021. Accessed January 29, 2023. https://acsearch.acr.org/docs/69483/Narrative/

15. Starling A, Hernandez F, Hoxworth JM, et al. Sensitivity of MRI of the spine compared with CT myelography in orthostatic headache with CSF leak. *Neurology*. Nov 12 2013;81(20):1789-92. doi:10.1212/01.wnl.0000435555.13695.22

16. Corona-Cedillo R, Saavedra-Navarrete MT, Espinoza-Garcia JJ, Mendoza-Aguilar AN, Ternovoy SK, Roldan-Valadez E. Imaging Assessment of the Postoperative Spine: An Updated Pictorial Review of Selected Complications. *Biomed Res Int*. 2021;2021:9940001. doi:10.1155/2021/9940001

17. Fisher BM, Cowles S, Matulich JR, Evanson BG, Vega D, Dissanaike S. Is magnetic resonance imaging in addition to a computed tomographic scan necessary to identify clinically significant cervical spine injuries in obtunded blunt trauma patients? *Am J Surg*. Dec 2013;206(6):987-93; discussion 993-4. doi:10.1016/j.amjsurg.2013.08.021

18. Choi BW, Song KJ, Chang H. Ossification of the posterior longitudinal ligament: a review of literature. *Asian Spine J*. Dec 2011;5(4):267-76. doi:10.4184/asj.2011.5.4.267

19. American College of Radiology. ACR Appropriateness Criteria® Myelopathy. American College of Radiology (ACR). Updated 2020. Accessed January 29, 2023.

https://acsearch.acr.org/docs/69484/Narrative/

20. Behrbalk E, Salame K, Regev GJ, Keynan O, Boszczyk B, Lidar Z. Delayed diagnosis of cervical spondylotic myelopathy by primary care physicians. *Neurosurg Focus*. Jul 2013;35(1):E1. doi:10.3171/2013.3.Focus1374

21. Davies BM, Mowforth OD, Smith EK, Kotter MR. Degenerative cervical myelopathy. *Bmj*. Feb 22 2018;360:k186. doi:10.1136/bmj.k186

22. de Oliveira Vilaça C, Orsini M, Leite MA, et al. Cervical Spondylotic Myelopathy: What the Neurologist Should Know. Neurol Int. Nov 2 2016;8(4):6330. doi:10.4081/ni.2016.6330
23. Waly FJ, Abduljabbar FH, Fortin M, Nooh A, Weber M. Preoperative Computed
Tomography Myelography Parameters as Predictors of Outcome in Patients With
Degenerative Cervical Myelopathy: Results of a Systematic Review. Global Spine J. Sep
2017;7(6):521-528. doi:10.1177/2192568217701101

24. American College of Radiology. ACR Appropriateness Criteria[®] Suspected Spine Trauma American College of Radiology. Updated 2018. Accessed December 1, 2022.

https://acsearch.acr.org/docs/69359/Narrative/

 25. American College of Radiology. ACR Appropriateness Criteria[®] Inflammatory Back Pain: Known or Suspected Axial Spondyloarthritis. American College of Radiology (ACR). Updated
 2021. Accessed December 1, 2022. https://acsearch.acr.org/docs/3094107/Narrative/
 26. Koivikko MP, Koskinen SK. MRI of cervical spine injuries complicating ankylosing
 spondylitis. *Skeletal Radiol*. Sep 2008;37(9):813-9. doi:10.1007/s00256-008-0484-x
 27. Taljanovic MS, Hunter TB, Wisneski RJ, et al. Imaging characteristics of diffuse idiopathic
 skeletal hyperostosis with an emphasis on acute spinal fractures: review. *AJR Am J Roentgenol*. Sep 2009;193(3 Suppl):S10-9, Quiz S20-4. doi:10.2214/ajr.07.7102



28. American College of Radiology. ACR Appropriateness Criteria[®] Management of Vertebral Compression Fractures. American College of Radiology. Updated 2022. Accessed December 1, 2022. https://acsearch.acr.org/docs/70545/Narrative/

29. Alexandru D, So W. Evaluation and management of vertebral compression fractures. <u>Perm J. Fall 2012;16(4):46-51. doi:10.7812/tpp/12-037</u>

30. Grams AE, Gempt J, Förschler A. Comparison of spinal anatomy between 3-Tesla MRI and CT-myelography under healthy and pathological conditions. *Surg Radiol Anat*. Jul 2010;32(6):581-5. doi:10.1007/s00276-009-0601-0

31. Morita M, Miyauchi A, Okuda S, Oda T, Iwasaki M. Comparison between MRI and myelography in lumbar spinal canal stenosis for the decision of levels of decompression surgery. J Spinal Disord Tech. Feb 2011;24(1):31-6. doi:10.1097/BSD.0b013e3181d4c993 32. Naganawa T, Miyamoto K, Ogura H, Suzuki N, Shimizu K. Comparison of magnetic

resonance imaging and computed tomogram-myelography for evaluation of cross sections of cervical spinal morphology. *Spine (Phila Pa 1976)*. Jan 1 2011;36(1):50-6.

doi:10.1097/BRS.0b013e3181cb469c

33. Evidence-Based Clinical Guidelines for Multidisciplinary Spine Care: Diagnosis and Treatment of Lumbar Disc Herniation with Radiculopathy. North American Spine Society (NASS). Updated 2012. Accessed December 1, 2022.

https://www.spine.org/Portals/0/Assets/Downloads/ResearchClinicalCare/Guidelines/Lumb arDiscHerniation.pdf

34. Ozdoba C, Gralla J, Rieke A, Binggeli R, Schroth G. Myelography in the Age of MRI: Why We Do It, and How We Do It. *Radiol Res Pract*. 2011;2011:329017. doi:10.1155/2011/329017

35. Kim YS, Han IH, Lee IS, Lee JS, Choi BK. Imaging findings of solitary spinal bony lesions and the differential diagnosis of benign and malignant lesions. *J Korean Neurosurg Soc.*

2012;52(2):126-132. doi:10.3340/jkns.2012.52.2.126

36. NCCN Clinical Practice Guidelines in Oncology (NCCN Guidelines): Central Nervous System Cancers Version 2.2022. National Comprehensive Cancer Network (NCCN). Updated September 29, 2022. Accessed January 23, 2023.

https://www.nccn.org/professionals/physician_gls/pdf/cns.pdf

37. Ziu E, Viswanathan VK, Mesfin FB. Spinal Metastasis. StatPearls Publishing. Updated August 22, 2022. Accessed December 1, 2022.

https://www.ncbi.nlm.nih.gov/books/NBK441950/

<u>38. McDonald MA, Kirsch CFE, Amin BY, et al. ACR Appropriateness Criteria([®]) Cervical Neck</u> Pain or Cervical Radiculopathy. *J Am Coll Radiol*. May 2019;16(5s):S57-s76. doi:10.1016/j.jacr.2019.02.023

39. American College of Radiology. ACR Appropriateness Criteria[®] Suspected Spine Infection. American College of Radiology (ACR). Updated 2021. Accessed December 1, 2022. https://acsearch.acr.org/docs/3148734/Narrative/

40. Lener S, Hartmann S, Barbagallo GMV, Certo F, Thomé C, Tschugg A. Management of spinal infection: a review of the literature. *Acta Neurochir (Wien)*. Mar 2018;160(3):487-496. doi:10.1007/s00701-018-3467-2



41. Bond A, Manian FA. Spinal Epidural Abscess: A Review with Special Emphasis on Earlier Diagnosis. *Biomed Res Int.* 2016;2016:1614328. doi:10.1155/2016/1614328

42. Berbari EF, Kanj SS, Kowalski TJ, et al. 2015 Infectious Diseases Society of America (IDSA) Clinical Practice Guidelines for the Diagnosis and Treatment of Native Vertebral Osteomyelitis in Adults. *Clin Infect Dis*. Sep 15 2015;61(6):e26-46. doi:10.1093/cid/civ482

43. Düz B, Gocmen S, Secer HI, Basal S, Gönül E. Tethered cord syndrome in adulthood. J Spinal Cord Med. 2008;31(3):272-8. doi:10.1080/10790268.2008.11760722

44. Milhorat TH, Bolognese PA, Nishikawa M, et al. Association of Chiari malformation type I and tethered cord syndrome: preliminary results of sectioning filum terminale. *Surg Neurol*. Jul 2009;72(1):20-35. doi:10.1016/j.surneu.2009.03.008

45. Zalatimo O. Tethered Spinal Cord Syndrome. American Association of Neurological Surgeons (AANS). Accessed December 1, 2022.

https://www.aans.org/Patients/Neurosurgical-Conditions-and-Treatments/Tethered-Spinal-Cord-Syndrome

46. Whitson WJ, Lane JR, Bauer DF, Durham SR. A prospective natural history study of nonoperatively managed Chiari I malformation: does follow-up MRI surveillance alter surgical decision making? *J Neurosurg Pediatr*. Aug 2015;16(2):159-66.

doi:10.3171/2014.12.Peds14301

47. Timpone VM, Patel SH. MRI of a syrinx: is contrast material always necessary? AJR Am J Roentgenol. May 2015;204(5):1082-5. doi:10.2214/ajr.14.13310

48. American College of Radiology. ACR Appropriateness Criteria[®] Headache. American College of Radiology. Updated 2022. Accessed January 23, 2023.

https://acsearch.acr.org/docs/69482/Narrative/

<u>49. American College of Radiology. ACR Appropriateness Criteria® Headache-Child. American</u> <u>College of Radiology. Updated 2017. Accessed December 1, 2022.</u>

https://acsearch.acr.org/docs/69439/Narrative/

50. Strahle J, Smith BW, Martinez M, et al. The association between Chiari malformation Type I, spinal syrinx, and scoliosis. *J Neurosurg Pediatr*. Jun 2015;15(6):607-11. doi:10.3171/2014.11.Peds14135

51. Juvenile Scoliosis. Scoliosis Research Society (SRS). Accessed December 1, 2022. https://www.srs.org/professionals/online-education-and-resources/conditions-andtreatments/juvenile-scoliosis

52. American College of Radiology. ACR Appropriateness Criteria[®] Scoliosis-Child. American College of Radiology. Updated 2018. Accessed December 1, 2022.

https://acsearch.acr.org/docs/3101564/Narrative/

53. Trenga AP, Singla A, Feger MA, Abel MF. Patterns of congenital bony spinal deformity and associated neural anomalies on X-ray and magnetic resonance imaging. *J Child Orthop*. Aug 2016;10(4):343-52. doi:10.1007/s11832-016-0752-6

54. Ozturk C, Karadereler S, Ornek I, Enercan M, Ganiyusufoglu K, Hamzaoglu A. The role of routine magnetic resonance imaging in the preoperative evaluation of adolescent idiopathic scoliosis. *Int Orthop.* Apr 2010;34(4):543-6. doi:10.1007/s00264-009-0817-y



55. Strahle J, Muraszko KM, Kapurch J, Bapuraj JR, Garton HJ, Maher CO. Chiari malformation Type I and syrinx in children undergoing magnetic resonance imaging. *J Neurosurg Pediatr*. Aug 2011;8(2):205-13. doi:10.3171/2011.5.Peds1121

56. Radic JAE, Cochrane DD. Choosing Wisely Canada: Pediatric Neurosurgery

Recommendations. Paediatr Child Health. Sep 2018;23(6):383-387. doi:10.1093/pch/pxy012

57. Hertzler DA, 2nd, DePowell JJ, Stevenson CB, Mangano FT. Tethered cord syndrome: a review of the literature from embryology to adult presentation. *Neurosurg Focus*. Jul 2010;29(1):E1. doi:10.3171/2010.3.Focus1079

58. Shah LM, Salzman KL. Imaging of spinal metastatic disease. *Int J Surg Oncol.* 2011;2011:769753. doi:10.1155/2011/769753

59. Chhetri SK, Gow D, Shaunak S, Varma A. Clinical assessment of the sensory ataxias; diagnostic algorithm with illustrative cases. *Pract Neurol*. Aug 2014;14(4):242-51. doi:10.1136/practneurol-2013-000764

60. Foster H, Drummond P, Jandial S, Clinch J, Wood M, Driscoll S. Evaluation of gait disorders in children. BMJ Best Practice. Updated February 23, 2021. Accessed January 23, 2023. https://bestpractice.bmj.com/topics/en-us/709

61. Standford Medicine. Gait Abnormalities. Stanford University. Accessed January 23, 2023. https://stanfordmedicine25.stanford.edu/the25/gait.html

62. Haynes KB, Wimberly RL, VanPelt JM, Jo CH, Riccio AI, Delgado MR. Toe Walking: A Neurological Perspective After Referral From Pediatric Orthopaedic Surgeons. *J Pediatr* Orthop. Mar 2018;38(3):152-156. doi:10.1097/bpo.00000000001115

63. Marshall FJ. Approach to the elderly patient with gait disturbance. *Neurol Clin Pract*. Jun 2012;2(2):103-111. doi:10.1212/CPJ.0b013e31825a7823

64. Pirker W, Katzenschlager R. Gait disorders in adults and the elderly : A clinical guide. Wien Klin Wochenschr. Feb 2017;129(3-4):81-95. doi:10.1007/s00508-016-1096-4

65. Vitzthum HE, Dalitz K. Analysis of five specific scores for cervical spondylogenic

myelopathy. Eur Spine J. Dec 2007;16(12):2096-103. doi:10.1007/s00586-007-0512-x

66. Pomerantz SR. Myelography: modern technique and indications. *Handb Clin Neurol*. 2016;135:193-208. doi:10.1016/b978-0-444-53485-9.00010-6

67. Ahmed A. MRI features of disseminated 'drop metastases'. *S Afr Med J*. Jul 2008;98(7):522-3.

68. Batool A, Kasi A. Leptomeningeal Carcinomatosis. StatPearls Publishing

<u>Copyright © 2022, StatPearls Publishing LLC. Updated April 5, 2022. Accessed December 1, 2022. https://www.ncbi.nlm.nih.gov/books/NBK499862/</u>

69. Dias M, Partington M. Congenital Brain and Spinal Cord Malformations and Their Associated Cutaneous Markers. *Pediatrics*. Oct 2015;136(4):e1105-19. doi:10.1542/peds.2015-2854



POLICY HISTORY

Date	Summary
<u>May 2023</u>	Updated references
	Updated background section
	Clarified pathological reflexes
	Added pseudoarthrosis to surgery section
	Added "Further evaluation of indeterminate or questionable
	findings on prior imaging":
	Clarified cerebellar ataxia in gait table
	Removed radicular pain and malaise from Isolated Back Pain in
	the Pediatric population: Red flags.
	Removed Additional Resources
	General Information moved to beginning of guideline with added
	statement on clinical indications not addressed in this guideline
	Added statement regarding further evaluation of indeterminate
	findings on prior imaging
March 2022	Added
	 Combination request for overlapping body part statement
	• Clarified muscle weakness not related to plexopathy or peripheral
	neuropathy
	• Clarified bowel and bladder dysfunction – not related to an inherent
	bowel or bladder problem
	Descriptions for tethered cord
	Clarified CT myelogram section
	Background section of Drop Metastases
	Background section of Leptomeningeal Carcinomatosis
	Clarified toe walking in pediatric patient with myelopathy for
	thoracic spine
	Removed
	• Removed from combination section syrinx and syringomyelia and
	added subsection for cervical and thoracic spine section
	• Removed pediatric back pain from the total spine combination
	section
April 2021	Added/modified
	Modified section on neurological deficits
	 Back pain in a child added/modified red flags
	○ Gait table in background
	 Post-surgical modified/clarified surgical criteria for
	combination exams and surgeon preference for exam
	t ype
	 Removed myelopathy combination studies

	- Undeted /edded MAC Orithmic
	→ Updated/added MS Criteria
	 Combination section for initial imaging and
	follow up
	 Added pediatric MS
	 Modified known tumor imaging into primary and
	metastatic disease
	 Added toe walking for pediatric patients
	 Modified Combination exam wording
May 2020	 For evaluation of neurologic deficits when new deficits are
	present
	Removed pars defect section
	 Added ankylosing spondylitis for evaluation of trauma/acute
	injury
	 Modified Initial imaging of new or increasing non-traumatic
	back pain or radiculopathy or back pain that occurs at night and
	wakes the patient from sleep with known active cancer and a
	tumor that tends to metastasize to the spine
	Added Imaging of Ossification of the Posterior Longitudinal
	Ligament (OPPL)
	Added Osteopathic Manipulative medicine to conservative care
	therapy
June 2019	Added:
	 new or worsening objective neuro deficits for chronic and
	acute back pain; CSF leak
	 last 6 months for allowable post op f/u period and removed
	EMG comment
	\circ red flags specifically for peds back pain and pain related to
	malignancy, infection, inflammation
	 new sections: pars defect; compression fractures; congenital
	abnormalities including section on scoliosis and vertebral
	anomalies in children w/back pain;
	 For combination studies cervical/thoracic/lumbar added
	drop metastasis, tumor evaluation for neurocutaneous
	syndromes, and abnormalities associated w/Arnold Chiari,
	as well as separate indication for tethered cord or spinal
	as well as separate indication for tethered cord or spinal dysraphism
	dysraphism
	dysraphism → Spinal cord stimulator
	dysraphism

REFERENCES

1. Evidence Based Clinical Guidelines for Multidisciplinary Spine Care: Diagnosis and Treatment of Cervical Radiculopathy from Degenerative Disorders. North American Spine Society (NASS). Updated 2010. Accessed November 9, 2021.

https://www.spine.org/Portals/0/Assets/Downloads/ResearchClinicalCare/Guidelines/CervicalR adiculopathy.pdf

2. Acharya AB, Fowler JB. Chaddock Reflex. StatPearls Publishing. Updated August 1, 2021. Accessed November 9, 2021. <u>https://www.ncbi.nlm.nih.gov/books/NBK519555/</u>

3. Albert TJ, Murrell SE. Surgical management of cervical radiculopathy. *J Am Acad Orthop Surg*. Nov-Dec 1999;7(6):368-76. doi:10.5435/00124635-199911000-00003

4. Moore KR, Tsuruda JS, Dailey AT. The value of MR neurography for evaluating extraspinal neuropathic leg pain: a pictorial essay. *AJNR Am J Neuroradiol*. Apr 2001;22(4):786-94.

5. Dydyk AM, Hameed S. Lumbosacral Plexopathy. StatPearls Publishing

Copyright © 2022, StatPearls Publishing LLC. Updated November 7, 2021. Accessed February 25, 2022. <u>https://www.ncbi.nlm.nih.gov/books/NBK556030/</u>

6. Teoli D, Rocha Cabrero F, Ghassemzadeh S. Lhermitte Sign. StatPearls Publishing. Updated June 29, 2021. Accessed November 9, 2021. <u>https://www.ncbi.nlm.nih.gov/books/NBK493237/</u>
7. Allegri M, Montella S, Salici F, et al. Mechanisms of low back pain: a guide for diagnosis and therapy. *F1000Res*. 2016;5doi:10.12688/f1000research.8105.2

8. American Association of Neurological Surgeons, Congress of Neurological Surgeons. Five things physicians and patients should question: Don't obtain imaging (plain radiographs, magnetic resonance imaging, computed tomography [CT], or other advanced imaging) of the spine in patients with non-specific acute low back pain and without red flags. Choosing Wisely Initiative ABIM Foundation. Updated 2020. Accessed November 9, 2021.

https://www.choosingwisely.org/clinician-lists/american-association-neurological-surgeonsimaging-for-nonspecific-acute-low-back-pain/

9. Jarvik JG, Gold LS, Comstock BA, et al. Association of early imaging for back pain with clinical outcomes in older adults. *Jama*. Mar 17 2015;313(11):1143 53. doi:10.1001/jama.2015.1871 10. Last AR, Hulbert K. Chronic low back pain: evaluation and management. *Am Fam Physician*. Jun 15 2009;79(12):1067 74.

11. Eubanks JD. Cervical radiculopathy: nonoperative management of neck pain and radicular symptoms. *Am Fam Physician*. Jan 1 2010;81(1):33-40.

12. North American Spine Society. Five things physicians and patients should question: Don't use electromyography (EMG) and nerve conduction studies (NCS) to determine the cause of axial lumbar, thoracic or cervical spine pain. Choosing Wisely Initiative ABIM Foundation. Updated 2021. Accessed November 9, 2021. <u>https://www.choosingwisely.org/clinician-lists/nass-emg-nerve-conduction-studies-to-determine-cause-of-spine-pain/</u>

13. American College of Radiology. ACR Appropriateness Criteria[®] Back Pain–Child. American College of Radiology (ACR). Updated 2016. Accessed November 10, 2021. https://acsearch.acr.org/docs/3099011/Narrative/



14. Bernstein RM, Cozen H. Evaluation of back pain in children and adolescents. *Am Fam Physician*. Dec 1 2007;76(11):1669-76.

15. Feldman DS, Straight JJ, Badra MI, Mohaideen A, Madan SS. Evaluation of an algorithmic approach to pediatric back pain. *J Pediatr Orthop*. May Jun 2006;26(3):353–7. doi:10.1097/01.bpo.0000214928.25809.f9

16. Rao D, Scuderi G, Scuderi C, Grewal R, Sandhu SJ. The Use of Imaging in Management of Patients with Low Back Pain. *J Clin Imaging Sci.* 2018;8:30. doi:10.4103/jcis.JCIS_16_18 17. American College of Radiology. ACR Appropriateness Criteria[®] Low Back Pain. American College of Radiology (ACR). Updated 2021. Accessed November 10, 2021. https://acsearch.acr.org/docs/69483/Narrative/

18. Starling A, Hernandez F, Hoxworth JM, et al. Sensitivity of MRI of the spine compared with CT myelography in orthostatic headache with CSF leak. *Neurology*. Nov 12 2013;81(20):1789-92. doi:10.1212/01.wnl.0000435555.13695.22

19. Corona-Cedillo R, Saavedra-Navarrete MT, Espinoza-Garcia JJ, Mendoza-Aguilar AN, Ternovoy SK, Roldan-Valadez E. Imaging Assessment of the Postoperative Spine: An Updated Pictorial Review of Selected Complications. *Biomed Res Int*. 2021;2021:9940001. doi:10.1155/2021/9940001

20. Fisher BM, Cowles S, Matulich JR, Evanson BG, Vega D, Dissanaike S. Is magnetic resonance imaging in addition to a computed tomographic scan necessary to identify clinically significant cervical spine injuries in obtunded blunt trauma patients? *Am J Surg*. Dec 2013;206(6):987-93; discussion 993-4. doi:10.1016/j.amjsurg.2013.08.021

21. Choi BW, Song KJ, Chang H. Ossification of the posterior longitudinal ligament: a review of literature. *Asian Spine J.* Dec 2011;5(4):267-76. doi:10.4184/asj.2011.5.4.267

22. American College of Radiology. ACR Appropriateness Criteria[®] Myelopathy. American College of Radiology (ACR). Updated 2020. Accessed November 9, 2021.

https://acsearch.acr.org/docs/69484/Narrative/

23. Behrbalk E, Salame K, Regev GJ, Keynan O, Boszczyk B, Lidar Z. Delayed diagnosis of cervical spondylotic myelopathy by primary care physicians. *Neurosurg Focus*. Jul 2013;35(1):E1. doi:10.3171/2013.3.Focus1374

24. Davies BM, Mowforth OD, Smith EK, Kotter MR. Degenerative cervical myelopathy. *Bmj*. Feb 22 2018;360:k186. doi:10.1136/bmj.k186

25. de Oliveira Vilaça C, Orsini M, Leite MA, et al. Cervical Spondylotic Myelopathy: What the Neurologist Should Know. *Neurol Int*. Nov 2 2016;8(4):6330. doi:10.4081/ni.2016.6330 26. Waly FJ, Abduljabbar FH, Fortin M, Nooh A, Weber M. Preoperative Computed Tomography Myelography Parameters as Predictors of Outcome in Patients With Degenerative Cervical Myelopathy: Results of a Systematic Review. *Global Spine J*. Sep 2017;7(6):521–528. doi:10.1177/2192568217701101

27. American College of Radiology. ACR Appropriateness Criteria[®] Suspected Spine Trauma American College of Radiology. Updated 2018. Accessed November 9, 2021. https://acsearch.acr.org/docs/69359/Narrative/



 28. American College of Radiology. ACR Appropriateness Criteria[®] Inflammatory Back Pain: Known or Suspected Axial Spondyloarthritis. American College of Radiology (ACR). Updated
 2021. Accessed November 10, 2021. <u>https://acsearch.acr.org/docs/3094107/Narrative/</u>
 29. Koivikko MP, Koskinen SK. MRI of cervical spine injuries complicating ankylosing spondylitis.

Skeletal Radiol. Sep 2008;37(9):813-9. doi:10.1007/s00256-008-0484-x

30. Taljanovic MS, Hunter TB, Wisneski RJ, et al. Imaging characteristics of diffuse idiopathic skeletal hyperostosis with an emphasis on acute spinal fractures: review. *AJR Am J Roentgenol*. Sep 2009;193(3 Suppl):S10-9, Quiz S20-4. doi:10.2214/ajr.07.7102

31. American College of Radiology. ACR Appropriateness Criteria® Management of Vertebral Compression Fractures. American College of Radiology. Updated 2018. Accessed November 10, 2021. https://acsearch.acr.org/docs/70545/Narrative/

32. Alexandru D, So W. Evaluation and management of vertebral compression fractures. *Perm* J. Fall 2012;16(4):46-51. doi:10.7812/tpp/12-037

33. Grams AE, Gempt J, Förschler A. Comparison of spinal anatomy between 3-Tesla MRI and CT-myelography under healthy and pathological conditions. *Surg Radiol Anat*. Jul 2010;32(6):581-5. doi:10.1007/s00276-009-0601-0

 Morita M, Miyauchi A, Okuda S, Oda T, Iwasaki M. Comparison between MRI and myelography in lumbar spinal canal stenosis for the decision of levels of decompression surgery. J Spinal Disord Tech. Feb 2011;24(1):31 6. doi:10.1097/BSD.0b013e3181d4c993
 Naganawa T, Miyamoto K, Ogura H, Suzuki N, Shimizu K. Comparison of magnetic resonance imaging and computed tomogram myelography for evaluation of cross sections of cervical spinal morphology. Spine (Phila Pa 1976). Jan 1 2011;36(1):50–6. doi:10.1097/BRS.0b013e3181cb469c

36. Evidence-Based Clinical Guidelines for Multidisciplinary Spine Care: Diagnosis and Treatment of Lumbar Disc Herniation with Radiculopathy. North American Spine Society (NASS). Updated 2012. Accessed November 11, 2021.

https://www.spine.org/Portals/0/Assets/Downloads/ResearchClinicalCare/Guidelines/LumbarD iscHerniation.pdf

37. Ozdoba C, Gralla J, Rieke A, Binggeli R, Schroth G. Myelography in the Age of MRI: Why We Do It, and How We Do It. *Radiol Res Pract*. 2011;2011:329017. doi:10.1155/2011/329017

38. Kim YS, Han IH, Lee IS, Lee JS, Choi BK. Imaging findings of solitary spinal bony lesions and the differential diagnosis of benign and malignant lesions. *J Korean Neurosurg Soc.* 2012;52(2):126-132. doi:10.3340/jkns.2012.52.2.126

39. NCCN Clinical Practice Guidelines in Oncology (NCCN Guidelines): Central Nervous System Cancers Version 2.2021. National Comprehensive Cancer Network (NCCN). Updated September 8, 2021. Accessed February 22, 2022.

https://www.nccn.org/professionals/physician_gls/pdf/cns.pdf

40. Ziu E, Viswanathan VK, Mesfin FB. Spinal Metastasis. StatPearls Publishing. Updated August 27, 2021. Accessed November 10, 2021. <u>https://www.ncbi.nlm.nih.gov/books/NBK441950/</u>
41. McDonald MA, Kirsch CFE, Amin BY, et al. ACR Appropriateness Criteria([®]) Cervical Neck Pain or Cervical Radiculopathy. *J Am Coll Radiol*. May 2019;16(5s):S57-s76.
doi:10.1016/i.jacr.2019.02.023

42. American College of Radiology. ACR Appropriateness Criteria[®] Suspected Spine Infection. American College of Radiology (ACR). Updated 2021. Accessed November 10, 2021. https://acsearch.acr.org/docs/3148734/Narrative/

43. Lener S, Hartmann S, Barbagallo GMV, Certo F, Thomé C, Tschugg A. Management of spinal infection: a review of the literature. *Acta Neurochir (Wien)*. Mar 2018;160(3):487-496. doi:10.1007/s00701-018-3467-2

44. Bond A, Manian FA. Spinal Epidural Abscess: A Review with Special Emphasis on Earlier Diagnosis. *Biomed Res Int*. 2016;2016:1614328. doi:10.1155/2016/1614328

45. Berbari EF, Kanj SS, Kowalski TJ, et al. 2015 Infectious Diseases Society of America (IDSA) Clinical Practice Guidelines for the Diagnosis and Treatment of Native Vertebral Osteomyelitis in Adults. *Clin Infect Dis*. Sep 15 2015;61(6):e26-46. doi:10.1093/cid/civ482

46. Düz B, Gocmen S, Secer HI, Basal S, Gönül E. Tethered cord syndrome in adulthood. *J Spinal Cord Med.* 2008;31(3):272-8. doi:10.1080/10790268.2008.11760722

47. Milhorat TH, Bolognese PA, Nishikawa M, et al. Association of Chiari malformation type I and tethered cord syndrome: preliminary results of sectioning filum terminale. *Surg Neurol*. Jul 2009;72(1):20-35. doi:10.1016/j.surneu.2009.03.008

48. Zalatimo O. Tethered Spinal Cord Syndrome. American Association of Neurological Surgeons (AANS). Updated 2021. Accessed November 10, 2021.

https://www.aans.org/Patients/Neurosurgical-Conditions and Treatments/Tethered Spinal-Cord Syndrome

49. Whitson WJ, Lane JR, Bauer DF, Durham SR. A prospective natural history study of nonoperatively managed Chiari I malformation: does follow-up MRI surveillance alter surgical decision making? *J Neurosurg Pediatr*. Aug 2015;16(2):159-66. doi:10.3171/2014.12.Peds14301 50. Timpone VM, Patel SH. MRI of a syrinx: is contrast material always necessary? *AJR Am J Roentgenol*. May 2015;204(5):1082-5. doi:10.2214/ajr.14.13310

51. American College of Radiology. ACR Appropriateness Criteria[®] Headache. American College of Radiology. Updated 2019. Accessed November 1, 2021.

https://acsearch.acr.org/docs/69482/Narrative/

52. American College of Radiology. ACR Appropriateness Criteria[®] Headache-Child. American College of Radiology. Updated 2017. Accessed November 10, 2021.

https://acsearch.acr.org/docs/69439/Narrative/

53. Strahle J, Smith BW, Martinez M, et al. The association between Chiari malformation Type I, spinal syrinx, and scoliosis. *J Neurosurg Pediatr*. Jun 2015;15(6):607–11.

doi:10.3171/2014.11.Peds14135

54. Juvenile Scoliosis. Scoliosis Research Society (SRS). Updated 2021. Accessed November 10, 2021. <u>https://www.srs.org/professionals/online_education_and_resources/conditions_and_treatments/juvenile-scoliosis</u>

55. American College of Radiology. ACR Appropriateness Criteria[®] Scoliosis-Child. American College of Radiology. Updated 2018. Accessed November 10, 2021.

https://acsearch.acr.org/docs/3101564/Narrative/



56. Trenga AP, Singla A, Feger MA, Abel MF. Patterns of congenital bony spinal deformity and associated neural anomalies on X-ray and magnetic resonance imaging. *J Child Orthop*. Aug 2016;10(4):343-52. doi:10.1007/s11832-016-0752-6

57. Ozturk C, Karadereler S, Ornek I, Enercan M, Ganiyusufoglu K, Hamzaoglu A. The role of routine magnetic resonance imaging in the preoperative evaluation of adolescent idiopathic scoliosis. *Int Orthop*. Apr 2010;34(4):543–6. doi:10.1007/s00264-009-0817-y

58. Strahle J, Muraszko KM, Kapurch J, Bapuraj JR, Garton HJ, Maher CO. Chiari malformation Type I and syrinx in children undergoing magnetic resonance imaging. *J Neurosurg Pediatr*. Aug 2011;8(2):205-13. doi:10.3171/2011.5.Peds1121

59. Radic JAE, Cochrane DD. Choosing Wisely Canada: Pediatric Neurosurgery

Recommendations. *Paediatr Child Health*. Sep 2018;23(6):383-387. doi:10.1093/pch/pxy012 60. Hertzler DA, 2nd, DePowell JJ, Stevenson CB, Mangano FT. Tethered cord syndrome: a review of the literature from embryology to adult presentation. *Neurosurg Focus*. Jul 2010;29(1):E1. doi:10.3171/2010.3.Focus1079

61. Shah LM, Salzman KL. Imaging of spinal metastatic disease. *Int J Surg Oncol*. 2011;2011;769753. doi:10.1155/2011/769753

62. Akgul O, Ozgocmen S. Classification criteria for spondyloarthropathies. *World J Orthop*. Dec 18 2011;2(12):107-15. doi:10.5312/wjo.v2.i12.07

63. Bennett AN, Marzo-Ortega H, Rehman A, Emery P, McGonagle D. The evidence for wholespine MRI in the assessment of axial spondyloarthropathy. *Rheumatology (Oxford)*. Mar 2010;49(3):426-32. doi:10.1093/rheumatology/kep427

64. Ostergaard M, Lambert RG. Imaging in ankylosing spondylitis. *Ther Adv Musculoskelet Dis*. Aug 2012;4(4):301-11. doi:10.1177/1759720x11436240

65. Sieper J, Rudwaleit M, Baraliakos X, et al. The Assessment of SpondyloArthritis international Society (ASAS) handbook: a guide to assess spondyloarthritis. *Ann Rheum Dis*. Jun 2009;68 Suppl 2:ii1-44. doi:10.1136/ard.2008.104018

66. Chhetri SK, Gow D, Shaunak S, Varma A. Clinical assessment of the sensory ataxias; diagnostic algorithm with illustrative cases. *Pract Neurol*. Aug 2014;14(4):242-51. doi:10.1136/practneurol-2013-000764

67. Foster H, Drummond P, Jandial S, Clinch J, Wood M, Driscoll S. Evaluation of gait disorders in children. BMJ Best Practice. Updated February 23, 2021. Accessed November 2, 2021. https://bestpractice.bmj.com/topics/en-us/709

68. Standford Medicine. Gait Abnormalities. Stanford University. Updated 2021. Accessed November 2, 2021. <u>https://stanfordmedicine25.stanford.edu/the25/gait.html</u>

69. Haynes KB, Wimberly RL, VanPelt JM, Jo CH, Riccio AI, Delgado MR. Toe Walking: A Neurological Perspective After Referral From Pediatric Orthopaedic Surgeons. *J Pediatr Orthop*. Mar 2018;38(3):152-156. doi:10.1097/bpo.000000000001115

70. Marshall FJ. Approach to the elderly patient with gait disturbance. *Neurol Clin Pract*. Jun 2012;2(2):103-111. doi:10.1212/CPJ.0b013e31825a7823

71. Pirker W, Katzenschlager R. Gait disorders in adults and the elderly : A clinical guide. *Wien Klin Wochenschr*. Feb 2017;129(3-4):81-95. doi:10.1007/s00508-016-1096-4



Page **25** of **28** Thoracic Spine CT 72. Vitzthum HE, Dalitz K. Analysis of five specific scores for cervical spondylogenic myelopathy. *Eur Spine J*. Dec 2007;16(12):2096-103. doi:10.1007/s00586-007-0512-x

73. Pomerantz SR. Myelography: modern technique and indications. *Handb Clin Neurol*. 2016;135:193-208. doi:10.1016/b978-0-444-53485-9.00010-6

74. Ahmed A. MRI features of disseminated 'drop metastases'. *S Afr Med J*. Jul 2008;98(7):522-3.

75. Batool A, Kasi A. Leptomeningeal Carcinomatosis. StatPearls Publishing Copyright © 2022, StatPearls Publishing LLC. Updated March 25, 2021. Accessed February 25, 2022. https://www.ncbi.nlm.nih.gov/books/NBK499862/

76. Dias M, Partington M. Congenital Brain and Spinal Cord Malformations and Their Associated Cutaneous Markers. *Pediatrics*. Oct 2015;136(4):e1105-19. doi:10.1542/peds.2015-2854

ADDITIONAL RESOURCES

1. Ando K, Imagama S, Kobayashi K, et al. Clinical Features of Thoracic Myelopathy: A Single-Center Study. J Am Acad Orthop Surg Glob Res Rev. Nov 2019;3(11)doi:10.5435/JAAOSGlobal D-18-00090

2. Budoff MJ, Khairallah W, Li D, et al. Trabecular bone mineral density measurement using thoracic and lumbar quantitative computed tomography. *Acad Radiol*. Feb 2012;19(2):179-83. doi:10.1016/j.acra.2011.10.006

3. Choosing Wisely Clinician Lists: Spine. ABIM Foundation. Updated 2021. Accessed January 3, 2022. <u>https://www.choosingwisely.org/clinician-lists/#keyword-spine&topic-</u>

area=Radiology&service=Imaging

4. D'Alessandro DM. Does This Sacral Dimple Need to be Evaluated? PediatricEducation.org[™]. Updated July 20, 2009. Accessed November 10, 2021.

https://pediatriceducation.org/2009/07/20/does this sacral dimple need to be evaluated/ 5. Graeber A, Cecava ND. *Vertebral Osteomyelitis*. StatPearls Publishing. Updated July 22, 2021. Accessed November 10, 2021. <u>https://www.ncbi.nlm.nih.gov/books/NBK532256/</u>

6. Hou X, Sun C, Liu X, et al. Clinical Features of Thoracic Spinal Stenosis associated Myelopathy: A Retrospective Analysis of 427 Cases. *Clin Spine Surg*. Mar 2016;29(2):86-9. doi:10.1097/bsd.000000000000081

7. North American Spine Society. Five things physicians and patients should question. Choosing Wisely Initiative ABIM Foundation. Updated 2021. Accessed November 9, 2021.

https://www.choosingwisely.org/societies/north-american-spine-society/

8. Müller D, Bauer JS, Zeile M, Rummeny EJ, Link TM. Significance of sagittal reformations in routine thoracic and abdominal multislice CT studies for detecting osteoporotic fractures and other spine abnormalities. *Eur Radiol*. Aug 2008;18(8):1696-702. doi:10.1007/s00330-008-0920-2

9. Stolper K, Haug JC, Christensen CT, Samsey KM, April MD. Prevalence of thoracic spine lesions masquerading as cauda equina syndrome: yield of a novel magnetic resonance imaging protocol. *Intern Emerg Med*. Dec 2017;12(8):1259–1264. doi:10.1007/s11739-016-1565-9



Reviewed / Approved by NIA Clinical Guideline Committee

Disclaimer: National Imaging Associates, Inc. (NIA) authorization policies do not constitute medical advice and are not intended to govern or otherwise influence the practice of medicine. These policies are not meant to supplant your normal procedures, evaluation, diagnosis, treatment and/or care plans for your patients. Your professional judgement must be exercised and followed in all respects with regard to the treatment and care of your patients. These policies apply to all Evolent Health LLC subsidiaries including, but not limited to, National Imaging Associates ("NIA"). The policies constitute only the reimbursement and coverage guidelines of NIA. Coverage for services varies for individual members in accordance with the terms and conditions of applicable Certificates of Coverage, Summary Plan Descriptions, or contracts with governing regulatory agencies. NIA reserves the right to review and update the guidelines at its sole discretion. Notice of such changes, if necessary, shall be provided in accordance with the terms and conditions of provider agreements and any applicable laws or regulations.

GENERAL INFORMATION

It is an expectation that all patients receive care/services from a licensed clinician. All
appropriate supporting documentation, including recent pertinent office visit notes, laboratory
data, and results of any special testing must be provided. If applicable: All prior relevant imaging
results and the reason that alternative imaging cannot be performed must be included in the
documentation submitted.

Disclaimer: Magellan Healthcare service authorization policies do not constitute medical advice and are not intended to govern or otherwise influence the practice of medicine. These policies are not meant to supplant your normal procedures, evaluation, diagnosis, treatment and/or care plans for your patients. Your professional judgement must be exercised and followed in all respects with regard to the treatment and care of your patients. These policies apply to all Magellan Healthcare subsidiaries including, but not limited to, National Imaging Associates ("Magellan"). The policies constitute only the reimbursement and coverage guidelines of Magellan. Coverage for services varies for individual members in accordance with the terms and conditions of applicable Certificates of Coverage, Summary Plan Descriptions, or contracts with governing regulatory agencies. Magellan reserves the right to review and update the guidelines at its sole discretion. Notice of such changes, if necessary, shall be provided in accordance with the terms and conditions of provider agreements and any applicable laws or regulations.

Page **28** of **28** Thoracic Spine CT

